# **Augmented Detection, Enhanced Workflow**

Lunit INSIGHT CXR is a state-of-the-art AI solution for chest x-ray that detects 10 different radiologic findings with 97-99% accuracy.

## ☑ Accurate and Efficient Reading

- · 97 99% Detection Accuracy
- · Max 20% Increase in Reading Performance

## ☑ Seamless Workflow Optimization

- · PACS Integration Supported
- · Worklist Triage Feature Available

# ☑ Validated in Major Publications

- · European Radiology 2019
- · Radiology 2019
- · Scientific Reports 2019
- · JAMA Network Open 2019
- · Clinical Infectious Diseases 2018
- · Radiology 2018



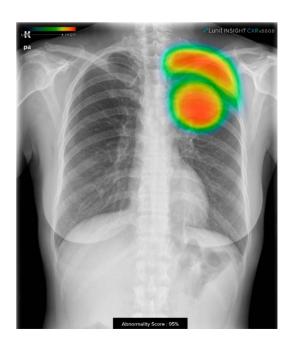

#### PERFORMANCE SUMMARY

Lunit INSIGHT CXR boasts superior accuracy in the detection of major lung abnormalities in a chest x-ray image, with an average accuracy of 98.7%. Our studies show that with Lunit INSIGHT CXR, the reading performance of a physician can increase by 20% at the highest.

#### Reader Performance



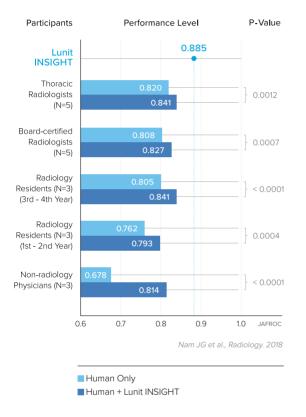

#### Accuracy by Radiologic Finding (N=2,992)

			in AUC
Atelectasis	99.4	Mediastinal Widening	98.5
Calcification	97.7	Nodule	97.6
Cardiomegaly	98.9	Pleural Effusion	99.7
Consolidation	98.6	Pneumoperitoneum	99.9
Fibrosis	98.8	Pneumothorax	99.7
Normal vs Abnormal			97.2

Internal Validation, October 2019

:- 1110

- \* Lunit INSIGHT CXR 3 detects all of the above 10 findings (customizable)
- \* Lunit INSIGHT CXR 2 detects only the following 3 findings: lung nodule/mass, consolidation and pneumothorax.

# WORKFLOW IMPROVEMENT WITH TRIAGE



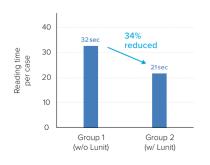

## Marine

| Marine
| Marine
| Marine
| Marine
| Marine
| Marine
| Marine
| Marine
| Marine
| Marine
| Marine
| Marine
| Marine
| Marine
| Marine
| Marine
| Marine
| Marine
| Marine
| Marine
| Marine
| Marine
| Marine
| Marine
| Marine
| Marine
| Marine
| Marine
| Marine
| Marine
| Marine
| Marine
| Marine
| Marine
| Marine
| Marine
| Marine
| Marine
| Marine
| Marine
| Marine
| Marine
| Marine
| Marine
| Marine
| Marine
| Marine
| Marine
| Marine
| Marine
| Marine
| Marine
| Marine
| Marine
| Marine
| Marine
| Marine
| Marine
| Marine
| Marine
| Marine
| Marine
| Marine
| Marine
| Marine
| Marine
| Marine
| Marine
| Marine
| Marine
| Marine
| Marine
| Marine
| Marine
| Marine
| Marine
| Marine
| Marine
| Marine
| Marine
| Marine
| Marine
| Marine
| Marine
| Marine
| Marine
| Marine
| Marine
| Marine
| Marine
| Marine
| Marine
| Marine
| Marine
| Marine
| Marine
| Marine
| Marine
| Marine
| Marine
| Marine
| Marine
| Marine
| Marine
| Marine
| Marine
| Marine
| Marine
| Marine
| Marine
| Marine
| Marine
| Marine
| Marine
| Marine
| Marine
| Marine
| Marine
| Marine
| Marine
| Marine
| Marine
| Marine
| Marine
| Marine
| Marine
| Marine
| Marine
| Marine
| Marine
| Marine
| Marine
| Marine
| Marine
| Marine
| Marine
| Marine
| Marine
| Marine
| Marine
| Marine
| Marine
| Marine
| Marine
| Marine
| Marine
| Marine
| Marine
| Marine
| Marine
| Marine
| Marine
| Marine
| Marine
| Marine
| Marine
| Marine
| Marine
| Marine
| Marine
| Marine
| Marine
| Marine
| Marine
| Marine
| Marine
| Marine
| Marine
| Marine
| Marine
| Marine
| Marine
| Marine
| Marine
| Marine
| Marine
| Marine
| Marine
| Marine
| Marine
| Marine
| Marine
| Marine
| Marine
| Marine
| Marine
| Marine
| Marine
| Marine
| Marine
| Marine
| Marine
| Marine
| Marine
| Marine
| Marine
| Marine
| Marine
| Marine
| Marine
| Marine
| Marine
| Marine
| Marine
| Marine
| Marine
| Marine
| Marine
| Marine
| Marine
| Marine
| Marine
| Marine
| Marine
| Marine
| Marine
| Marine
| Marine
| Marine
| Marine
| Marine
| Marine
| Marine
| Marine
| Marine
| Marine

# **CLINICAL CASES**



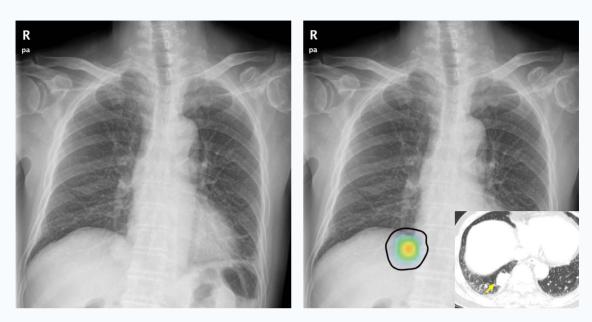

CASE 1 Lung cancer located in the right lower lobe.

Only 5 out of 10 radiologists detected this w/o Lunit. With Lunit, 9 were able to detect.



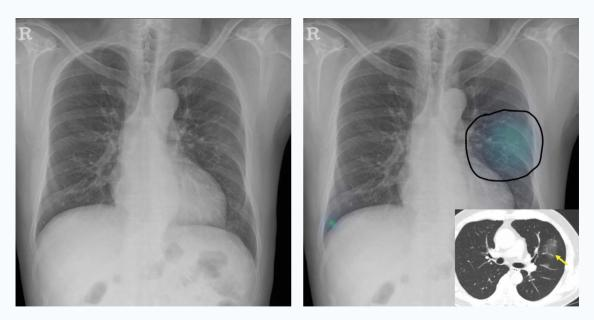

CASE 2 Pneumonia located in the left middle lung area.

None of 10 radiologists detected this w/o Lunit. With Lunit, 5 were able to detect.